

CASE REPORT

Addressing evaluation challenges and incorporating psychotherapeutic interventions in the diagnosis of functional seizures: A case report

Maria Marta Areco Pico^{1,2*}, **Cristina Tenreiro^{1,2}**, **Mercedes Sarudiansky^{1,2,3}**, **Carla Diamela Portinari²**, **Natalia Piris Mannucci²**, **Damian Eduardo Consalvo²**, **Luciana D'Alessio^{2,3,4}**, and **Guido Pablo Korman^{1,2,3}**

¹Psychology School Research Institute, Psychology School, University of Buenos Aires, Buenos Aires, Argentina

²Epilepsy Center, Ramos Mejía Hospital, Buenos Aires, Argentina

³National Scientific and Technical Research Council (CONICET), Buenos Aires, Argentina

⁴Institute of Cell Biology and Neurosciences, Medicine School, University of Buenos Aires – National Scientific and Technical Research Council (CONICET), Buenos Aires, Argentina

Abstract

Functional seizures (FSs) are a subset of functional neurological disorders frequently misdiagnosed due to their clinical overlap with neurological conditions. Unlike epileptic seizures, they occur without abnormal neuronal discharges and manifest through diverse motor, sensory, and cognitive symptoms. This case report presents the diagnostic trajectory of a patient initially misdiagnosed with stroke-related motor symptoms and later epilepsy, subsequently reevaluated at Ramos Mejía Hospital in Buenos Aires. A comprehensive multidisciplinary assessment involving a differential diagnosis process was conducted to confirm the diagnosis of FSs by ruling out epilepsy, autoimmune encephalitis, and concomitant psychosis. The implementation of targeted psychoeducation, symptom monitoring, and interventions based on the integrative cognitive model resulted in significant clinical improvement, including reduced seizure frequency and enhanced functional mobility. Furthermore, psychotherapeutic strategies facilitated patient acceptance of the diagnosis and adherence to treatment. This case underscores the diagnostic challenges associated with FSs and highlights the importance of a multidisciplinary, individualized approach to optimize symptom management and patient outcomes.

Keywords: Functional neurological disorders; Functional seizures; Misdiagnosis; Psychotherapeutic intervention; Diagnostic challenges

***Corresponding author:**
Maria Marta Areco Pico
(mariaareco77@uba.ar)

Citation: Pico MMA, Tenreiro C, Sarudiansky M *et al.* Addressing evaluation challenges and incorporating psychotherapeutic interventions in the diagnosis of functional seizures: A case report. *J Clin Basic Psychosom.* 2026;4(1):100-105.
doi: 10.36922/jcbp.8279

Received: December 29, 2024

Revised: March 4, 2025

Accepted: April 1, 2025

Published online: July 18, 2025

Copyright: © 2025 Author(s). This is an Open-Access article distributed under the terms of the Creative Commons Attribution License, permitting distribution, and reproduction in any medium, provided the original work is properly cited.

Publisher's Note: AccScience Publishing remains neutral with regard to jurisdictional claims in published maps and institutional affiliations.

1. Introduction

Functional neurological disorders (FND) are syndromes caused by neural network dysfunction rather than structural brain anomalies, including motor symptoms, functional seizures (FS), chronic functional dizziness, cognitive dysfunction, functional

somatosensory or visual symptoms, and functional speech symptoms.^{1,2} FS mimic epileptic seizures without abnormal brain discharges, presenting with various motor, sensory, or cognitive symptoms.^{3,4} Diagnosis is based on clinical signs differentiating FND from other conditions.^{5,6} FNDs are the second most frequent reason for consultation in outpatient neurological centers all over the world.⁷ Studies suggest a prevalence of FNDs in the range of 50 – 100 cases/100,000 people.⁸

This article details an FS case initially misdiagnosed as stroke, epilepsy, or autoimmune encephalitis. A psychotherapeutic program combining psychoeducation, cognitive behavioral therapy, mindfulness, and interpersonal therapy improved patient understanding, acceptance, and treatment adherence. The diagnostic steps and therapeutic outcomes of this case are illustrated in the paper.

2. Case presentation

2.1. Patient's information

A 52-year-old woman was admitted to Ramos Mejía Hospital (RMH) in January 2022, displaying incoherent speech, temporal and spatial disorientation, hallucinations, manual automatisms, and altered consciousness.

2.2. Previous medical history and treatment

The patient has a history of an accident in 2018 leading to motor disabilities, right hemiparesis, and language impairment. Subsequent ischemic strokes were reported in 2019 and 2020. In March 2020, she presented behavioral alterations, cognitive and language impairments, memory loss, and epileptic seizures, and was managed with lacosamide 100 mg every 12 h, valproic acid 250 mg every 12 h, and quetiapine 125 mg/day in the morning and 25 mg/day at night. Despite treatment, symptoms persisted, and a 2021 hospitalization led to the identification of her condition as status epilepticus, reinforcing the epilepsy diagnosis.

2.3. Clinical findings

The patient presented with incoherent speech, disorientation, automatisms, and altered consciousness. Two types of episodes were reported: brief episodes (2 – 3 min) with crying, tremors, and disorientation (type 1); and longer episodes (20 – 30 min) with oromandibular movements, hyperventilation, self-injury, and memory gaps (type 2). Both could manifest during wakefulness or sleep. With regard to these episodes, the patient described a lack of warning before their onset, post-episode confusion, and self-injury episodes marked by a gap in memory, followed by a period of drowsiness. Her family suspected that she experienced visual hallucinations during these episodes. Additional symptoms included

sleep disturbances, a history of depression, sleepwalking episodes, and headaches. Her motor difficulties required her to use a wheelchair for mobility. Diagnostic studies were initiated during hospitalization.

2.4. Diagnostic assessments/studies

Medical reports from a previous brain magnetic resonance imaging (MRI) described small chronic ischemic lesions, initially interpreted as evidence of a stroke in 2018, with hemiparetic sequelae. However, since this MRI was conducted at another hospital, the exact location and characteristics of the lesions remain unknown. Moreover, the patient's clinical presentation did not fully align with this diagnosis. A follow-up MRI (including diffusion and apparent diffusion coefficient mapping) (Figure 1) and computed tomography scan were normal. Neurologic examination, as part of the physical assessment, was normal and not congruent with the stroke history. These studies, along with the patient's clinical presentation, were collectively evaluated by professionals specializing in abnormal movements, epileptologists, and vascular specialists.

A 2-h electroencephalogram (EEG) was conducted due to suspected epileptic type 1 episodes, but no epileptiform activity was detected. Type 2 episodes suggested encephalitis, so autoimmune serum and cerebrospinal fluid analyses were conducted, yielding negative results. This panel utilized a fixed transfected cell method with indirect immunofluorescence as the detection technique. The tested antibodies and their cut-off values were: NMDA receptor, cut-off 1:10; contactin-associated protein 2, cut-off 1:10; AMPA receptor, cut-off 1:10; leucine-rich glioma-inactivated protein 1, cut-off 1:10; dipeptidyl aminopeptidase-like protein 6, cut-off 1:10; GABA B receptor, using monkey cerebellum as substrate, cut-off 1:50; tested antibodies were A-NMO-IgG, A-Hu (ANNA-1), A-Ri (ANNA-2), and A-Yo (PCA-1). Empirical immunotherapy was not considered due to the three-month wait time for results. A video-EEG was conducted, through which four events were observed without EEG correlation (Figure 2).

An informed consent was obtained, and a pseudonym was used for privacy. The case study was approved by RMH's ethics committee.

2.5. Presumptive diagnosis and treatment plan

The tests ruled out stroke, autoimmune encephalitis, and epilepsy, and, due to the patient's progression, chronic psychosis was also excluded. A diagnosis of FS was made based on clinical events and video-EEG results. The patient was referred to the mental health team, antiepileptic medication was gradually discontinued, and

lorazepam (3 mg/day) was added for insomnia. Quetiapine (125 mg/day) was continued for anxiety and insomnia.

2.6. Mental health intervention (Mental Health Team of the RMH Epilepsy Center)

After the diagnosis, the patient was referred to the mental health team at the RMH Epilepsy Center's – consisting of a psychiatrist and two psychologists specializing in FS – for monthly psychoeducational interviews (60 – 90 min each).

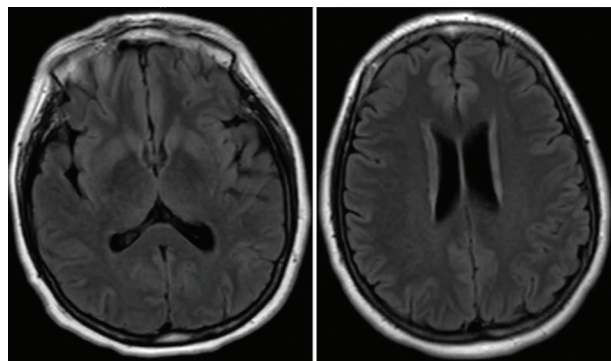

Figure 1. Magnetic resonance imaging findings. No abnormalities were observed in the evaluated anatomical structures. No signal abnormalities were observed in the diffusion. There is no evidence of chronic ischemic injury.

These sessions aimed to familiarize the patient and her family with the FS diagnosis and prepare her for psychotherapeutic treatment.

The initial session focused on differentiating FS from epilepsy, particularly in terms of etiology and EEG findings. The patient remained disengaged throughout the discussion.

Subsequent sessions focused on psychoeducation, with an emphasis on exploring the FS diagnosis and addressing symptom management. Grounding techniques were introduced to assist in managing seizures and motor symptoms, significantly enhancing the patient's ability to control her condition. As the sessions progressed, a notable improvement in seizure control and symptom moderation was observed. Family involvement in the psychoeducation process was encouraged.

An Excel spreadsheet for seizure tracking was implemented initially for recording occurrences and eventually for identifying triggers and behaviors post-seizures, although the family's consistency in maintaining these records varied.

By the fourth session, improved attention allowed for deeper psychoeducation using Brown and Reuber's

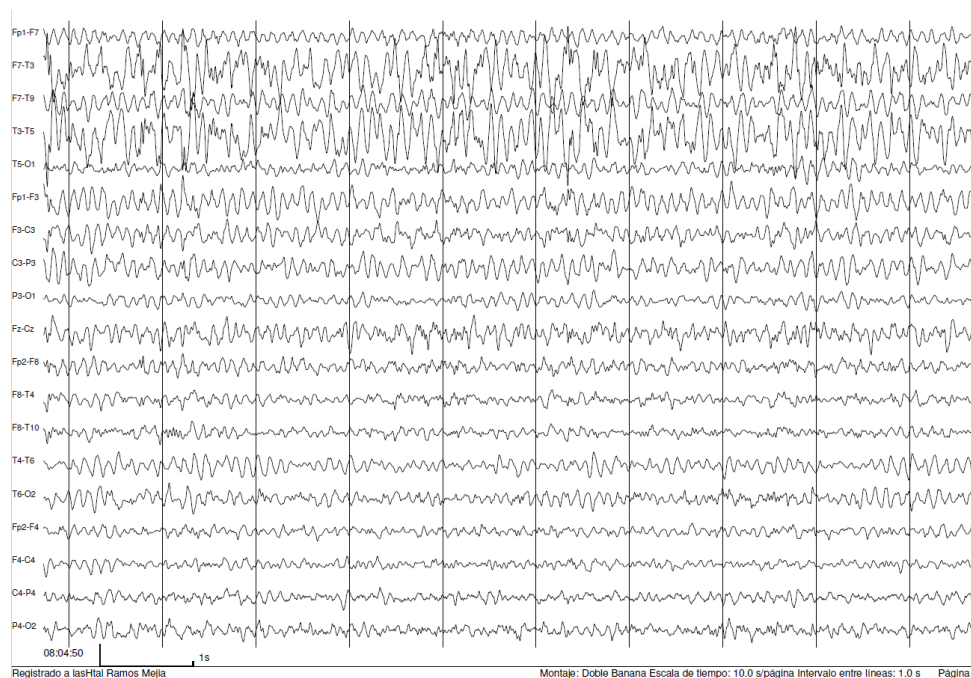

Figure 2. Video-electroencephalographic (EEG) finding. The tracing during the study showed movement artifacts without evidence of epileptiform activity. The patient presented four clinical events, characterized by abrupt onset of searching movements of the head to the sides, prima facie evidence of disorientation, and dystonic facial posture. Automatic gripping movements in both hands were observed. The patient did not respond to interrogation and continued with automatisms while issuing a phrase such as “where is the son?” The episodes extended in variable time from 15 min to 3 h. At the end of the events, the patient fell asleep.

integrative cognitive model (ICM),⁹ which highlights the brain's predictive role in perception and emotion. The model proposes that FS arises from the automatic activation of erroneous procedural representations (schemas), distorting perception and action. This disruption affects the integration of behavior, memory, identity, consciousness, and motor control.

Later sessions addressed family dynamics, encouraging the patient to engage actively, recognize prodromal seizure symptoms, and apply control techniques, such as mindfulness and breathing exercises.

Gradual mobility improvements became evident by the fifth session, and by the seventh, the patient had shifted to using a walking stick, demonstrating increased daily autonomy. Her growing interest in attending a day center prompted further tailored psychoeducation. In addition, during the seventh meeting, she exhibited enhanced alertness, fluency, and proactive engagement in family activities, and she began inquiring about her diagnosis and the rationale behind previous exclusions of other possible conditions or diagnoses.

Physiotherapy and psychological treatment were recommended. The series of interventions and psychoeducation enhanced the patient's understanding of her condition, fostering increased self-care, a proactive attitude, and progress toward acceptance and self-management.

3. Discussion

Diagnosing conditions, such as epilepsy, psychosis, FND, FS, stroke, and autoimmune encephalitis can be challenging due to overlapping symptoms and the absence of definitive tests. Healthcare professionals must conduct thorough evaluations for accurate diagnoses and appropriate treatment.

In this case report, we provide a comprehensive account of the medical history of a 52-year-old woman at RMH. Throughout the diagnostic process, various potential diagnoses were explored and excluded. Ultimately, the process culminated in the confirmation of FS as the underlying condition.

In this specific case of stroke, epilepsy, and autoimmune encephalitis with suspicion of concomitant psychosis were considered but subsequently ruled out based on diagnostic tests, the clinical presentation of symptoms and the case evolution.

Autoimmune epilepsy, an autoimmune disorder, involves immune-mediated neuroinflammation leading to diverse neurological symptoms, including psychiatric disorders, cognitive dysfunction, and seizures.¹⁰ Psychosis,

present in approximately 7% of epilepsy cases,¹¹ poses a challenge for those attempting to distinguish between psychotic symptoms and FS. FS and stroke symptoms can also be mistaken for each other, complicating accurate identification.¹²⁻¹⁴

FS treatments, including psychoeducational and psychotherapeutic interventions, demonstrate positive outcomes.¹⁵⁻¹⁹ Accepting the FS diagnosis by patients themselves may be challenging, underscoring the need of repeated psychoeducation to help them embrace the condition.²⁰ Etiological models, such as the ICM, place an emphasis on psychophysiological mechanisms, particularly sympathetic arousal responses.⁹ The implementation of grounding and mindfulness techniques based on understanding the predictive role of the brain can positively impact emotional regulation and symptom management in FS patients.

4. Conclusion

Diagnosing complex conditions, such as FS, stroke, and autoimmune epilepsy is challenging due to overlapping symptoms. In this case, an exhaustive diagnostic process identified FS, underscoring the difficulty of correlating electroencephalographic findings with diverse clinical manifestations. Psychoeducational interventions, followed by structured follow-ups before psychotherapeutic treatment, led to significant improvements in motor performance, cognitive abilities, and self-perception. Importantly, these interventions proved effective even in the absence of immediate access to specialized psychological treatment. This finding suggests that psychoeducation is an essential component of the therapeutic approach for patients with FS. It facilitates patient comprehension of their condition, mitigates stigma, and empowers active participation in their recovery process, as demonstrated in our case.

Acknowledgments

None.

Funding

This research was supported by Universidad de Buenos Aires, Argentina (grant no.: UBACyT20020170100274BA).

Conflict of interest

The authors declare that they have no competing interests.

Author contributions

Conceptualization: María Marta Areco Pico, Cristina Tenreyro, Luciana D'Alessio

Investigation: María Marta Areco Pico, Cristina Tenreyro, Carla Diamela Portinari, Natalia Piris Mannucci,

Damian Eduardo Consalvo, Luciana D'Alessio

Methodology: Maria Marta Areco Pico, Cristina Tenreyro, Mercedes Sarudiansky, Luciana D'Alessio, Guido Pablo Korman

Writing-original draft: Maria Marta Areco Pico, Cristina Tenreyro, Carla Diamela Portinari

Writing-review & editing: Maria Marta Areco Pico, Cristina Tenreyro, Mercedes Sarudiansky, Carla Diamela Portinari, Luciana D'Alessio,

Ethics approval and consent to participate

This study was approved by the Ethics Committee of Hospital Ramos Mejía. The patient provided written informed consent to participate in the study.

Consent for publication

Patient consented on the publication of their data.

Availability of data

Data are available from the corresponding author upon reasonable request.

References

1. Espay AJ, Aybek S, Carson A, *et al.* Current concepts in diagnosis and treatment of functional neurological disorders. *JAMA Neurol.* 2018;75(9):1132-1141.
doi: 10.1001/jamaneurol.2018.1264
2. Hallett M, Aybek S, Dworetzky BA, McWhirter L, Staab JP, Stone J. Functional neurological disorder: New subtypes and shared mechanisms. *Lancet Neurol.* 2022;21(6):537-550.
doi: 10.1016/S1474-4422(21)00422-1
3. Reuber M, Rawlings GH. Nonepileptic seizures - subjective phenomena. *Handb Clin Neurol.* 2016;139:283-296.
doi: 10.1016/B978-0-12-801772-2.00025-4
4. Nicholson TR, Carson A, Edwards MJ, *et al.* Outcome measures for functional neurological disorder: A review of the theoretical complexities. *J Neuropsychiatry Clin Neurosci.* 2020;32(1):33-42.
doi: 10.1176/appi.neuropsych.19060128
5. Stone J, Carson A. Functional neurologic symptoms: Assessment and management. *Neurol Clin.* 2011;29(1):1-18.
doi: 10.1016/j.ncl.2010.10.011
6. Carson A, Hallett M, Stone J. Assessment of patients with functional neurologic disorders. In: *Functional Neurologic Disorders (Handbook of Clinical Neurology)*. Elsevier; 2016:169-188.
doi: 10.1016/B978-0-12-801772-2.00015-1
7. Duncan R, Razvi S, Mulhern S. Newly presenting psychogenic nonepileptic seizures: Incidence, population characteristics, and early outcome from a prospective audit of a first seizure clinic. *Epilepsy Behav.* 2011;20(2):308-311.
doi: 10.1016/j.yebeh.2010.10.022
8. Villagrán A, Eldøen G, Duncan R, Aaberg KM, Hofoss D, Lossius MI. Incidence and prevalence of psychogenic nonepileptic seizures in a Norwegian county: A 10-year population-based study. *Epilepsia.* 2021;62(7):1528-1535.
doi: 10.1111/epi.16949
9. Brown RJ, Reuber M. Towards an integrative theory of psychogenic non-epileptic seizures (PNES). *Clin Psychol Rev.* 2016;47:55-70.
doi: 10.1016/j.cpr.2016.06.003
10. Wesselingh R, Butzkueven H, Buzzard K, Tarlinton D, O'Brien TJ, Monif M. Seizures in autoimmune encephalitis: Kindling the fire. *Epilepsia.* 2020;61(6):1033-1044.
doi: 10.1111/epi.16515
11. Clancy MJ, Clarke MC, Connor DJ, Cannon M, Cotter DR. The prevalence of psychosis in epilepsy: A systematic review and meta-analysis. *BMC Psychiatry.* 2014;14(1):75.
doi: 10.1186/1471-244X-14-75
12. Gargalas S, Weeks R, Khan-Bourne N, *et al.* Incidence and outcome of functional stroke mimics admitted to a hyperacute stroke unit. *J Neurol Neurosurg Psychiatry.* 2017;88(1):2-6.
doi: 10.1136/jnnp-2015-311114
13. Gibson LM, Whiteley W. The differential diagnosis of suspected stroke: A systematic review. *J R Coll Physicians Edinb.* 2013;43(2):114-118.
doi: 10.4997/JRCPE.2013.205
14. Hankey GJ, Blacker DJ. Is it a stroke? *BMJ.* 2015;350:h56.
doi: 10.1136/bmj.h56
15. Chen DK, Majmudar S, Ram A, *et al.* Change in illness perception is associated with short-term seizure burden outcome following video-EEG confirmation of psychogenic nonepileptic seizures. *Epilepsy Behav.* 2018;83:186-191.
doi: 10.1016/j.yebeh.2018.03.007
16. Goldstein LH, Mellers JDC, Landau S, *et al.* Cognitive behavioural therapy vs standardised medical care for adults with Dissociative non-Epileptic Seizures (CODES): A multicentre randomised controlled trial protocol. *BMC Neurol.* 2015;15(1):98.
doi: 10.1186/s12883-015-0350-0
17. Howlett S, Reuber M. An augmented model of brief psychodynamic interpersonal therapy for patients with nonepileptic seizures. *Psychotherapy (Chic).* 2009;46(1):125-138.
doi: 10.1037/a0015138

18. LaFrance WC, Miller IW, Ryan CE, *et al.* Cognitive behavioral therapy for psychogenic nonepileptic seizures. *Epilepsy Behav.* 2009;14(4):591-596.
doi: 10.1016/j.yebeh.2009.02.016
19. Zaroff CM, Myers L, Barr WB, Luciano D, Devinsky O. Group psychoeducation as treatment for psychological nonepileptic seizures. *Epilepsy Behav.* 2004;5(4):587-592.
doi: 10.1016/j.yebeh.2004.03.005
20. Reuber M. Dissociative (non-epileptic) seizures: Tackling common challenges after the diagnosis. *Pract Neurol.* 2019;19(4):332-341.
doi: 10.1136/practneurol-2018-002177